# ROLE OF ULTRASOUND IN EVALUATION OF BREAST DISEASES (WITH FOCUS ON BI-RADS 1-3 VS. BI-RADS 4-5): A STUDY OF 131 CASES

Pankaj Sharma<sup>1</sup>

<sup>1</sup>Consultant Radiologist, Department of Radiology, Luanda Medical Centre, Luanda, Angola.

## ABSTRACT

## BACKGROUND

Ultrasound is a radiation free, readily available imaging modality that is routinely used for evaluation of breast. The patient usually are for routine checkup to nonspecific symptoms with few showing specific signs and symptoms. In this study, an attempt has been made to understand the role of ultrasound in diagnosing benign lesions with a drawback focused on early malignant lesion. Also, the differentiation of solid and cystic lesions can reduce biopsy.

## MATERIALS AND METHODS

This study was done retrospectively evaluating 131 consecutive patients. The ultrasound study included evaluation of mainly female patients with few male cases.

## RESULTS

Most common lesions were benign lesions. Among these benign lesions, fibroadenomas and fibrocystic disease were the commonest. However, there were no early malignant lesion seen in this study.

## CONCLUSION

Breast ultrasound is choice of investigation in benign breast diseases. Also, such lesions can be easily followed up at primary level. However, there is a limited role in detecting early malignant lesions, which will require additional workup at a higher level especially in high-risk groups.

## **KEYWORDS**

Benign Breast Disease, Fibroadenoma, Fibrocystic Disease, BI-RADS.

**HOW TO CITE THIS ARTICLE:** Pankaj S. Role of ultrasound in evaluation of breast diseases (with focus on BI-RADS 1-3 vs. BI-RADS 4-5): A study of 131 cases. J. Evid. Based Med. Healthc. 2016; 3(83), 4519-4525. DOI: 10.18410/jebmh/2016/958

## BACKGROUND

Ultrasound is a routinely used imaging modality for evaluation of breast diseases. The majority of breast lesions is benign. Breast cancer is the most common malignancy in women in western countries, however, the benign diseases are far more frequent.<sup>(1)</sup> Benign diseases can be easily diagnosed and followed up with ultrasound. Also, there is a reduction of unnecessary biopsies following diagnosis of benign cysts. A retrospective study of 131 patients was done.

## AIM AND OBJECTIVES

- 1. To evaluate the role of ultrasound in breast diseases and grade it by BI-RADS system.
- 2. To highlight its importance in the diagnosis of benign breast lesions.
- 3. To highlight the limitation of ultrasound in certain benign and early malignant lesions.

Financial or Other, Competing Interest: None. Submission 20-09-2016, Peer Review 28-09-2016, Acceptance 11-10-2016, Published 17-10-2016. Corresponding Author: Dr. Pankaj Sharma, House No. 28/13, PD Tandon Marg, Laxman Chowk, Dehradun-248001, Uttarakhand, India. E-mail: sharmapankaj29@gmail.com DOI: 10.184001/jebmh/2016/958



#### **MATERIALS AND METHODS**

This study was done retrospectively by evaluating 131 consecutive patients between 2015 to 2016. These patients were referred for breast related problems as well as for screening study. Dedicated ultrasound was performed by a radiologist. Operator technique used: The patient in supine position with evaluation of breast usually in clockwise fashion using high frequency linear probe on Medison ultrasound machine. There were 124 number of females and 7 males for this study. The age group ranged from 15 months to 64 years. The distribution shown in chart, 1. BI-RADS score was assigned to the lesions. BI-RADS final assessment score per breast (Score of 1-Negative; 2-Benign; 3-Probably benign; 4-Suspicion of malignancy; or 5-Highly suggestive of malignancy) was also done.

## RESULTS

The lesions found were fibroadenoma (23 cases), fibrocystic disease (22 cases of multiple cysts and 15 cases of simple cyst), coexistence of fibroadenoma and fibrocystic disease (6 cases), breast implants (7 cases), focal fat inflammation (2 cases), pseudogynaecomastia (2 cases), postoperative scarring (2 cases), duct ectasia (2 cases), acute mastitis and abscess (4 cases), mastectomy (1 case), intraductal papilloma (1 case), intramammary lymph nodes (7 cases). Most of aforementioned lesions were BI-RADS 2 and few BI-RADS 3 especially few

fibroadenomas and postoperative scars, axillary lymph nodes (80 cases) and BI-RADS 4 malignant lesion (1 case). One case of blood-tinged nipple discharge was seen in which the ultrasound study was normal (BI-RADS 1). The lesions are shown in chart 2. There were 45 cases of BI-RADS 1 breast, 70 cases of BI-RADS 2 breast lesions (with 5 cases suggestive of BI-RADS 3 breast lesions), 1 case of BI-RADS 4 breast lesions and no case of BI-RADS 5, which are shown in Chart 3.

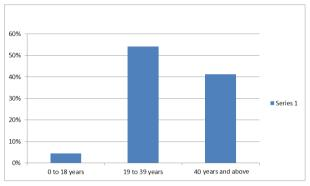



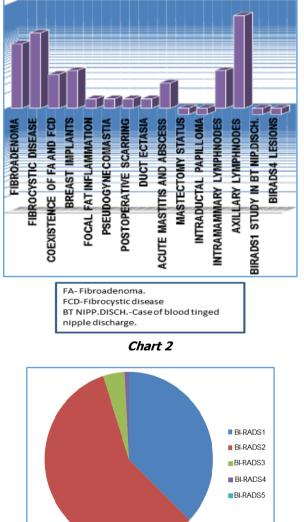

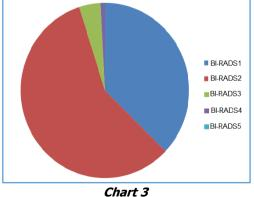

Image 1. BI-RADS 2 Lesion. Sonomammogram of a Male Patient Revealed Pseudogynecomastia with Fibrocystic Disease

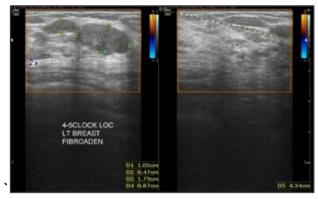

Image 2a

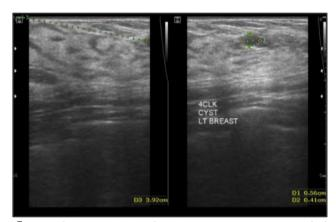

Image 2b. BI-RADS 2 Lesion. Sonomammogram Revealed Coexisting Fibroadenoma and Fibrocystic Disease.

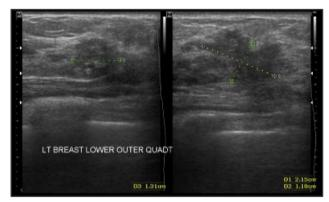

Image 3. BI-RADS 2 Lesion. Sonomammogram Revealed a Speculated Lesion, which Corresponded to the Scar Site. However, the Differential is Recurrence of Malignancy, but the Lesion was Stable

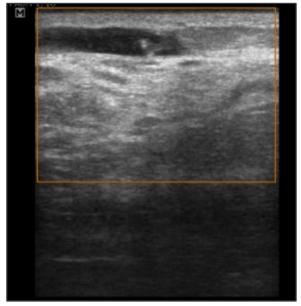

Image 4. BI-RADS 3 Lesion. Sonomammogram Revealed Intraductal Papilloma with Close to Nipple

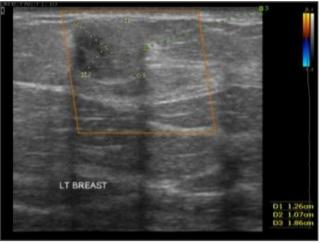

Image 5a

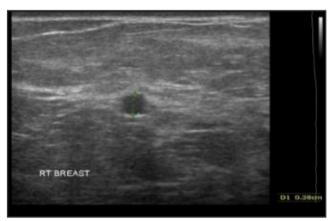

Image 5b

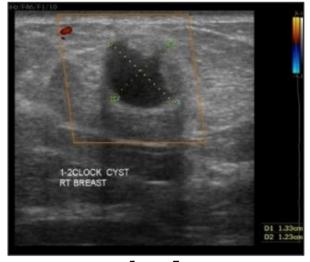

Image 5c Image 5. BI-RADS 2 and 3 Lesions. Patient Sonomammogram Revealed Fibrocystic Disease (5b). There were Nodules with Early (5a) to Marked Necrosis (5c), which were Assigned BI-RADS 3 Category with Differential Including Necrotic Intramammary Lymph Nodes, Fibrocystic Disease and Fat Necrosis

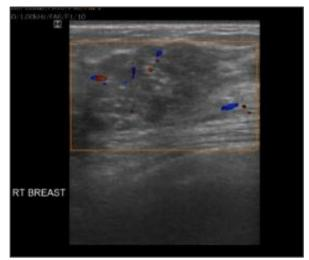

Image 6a

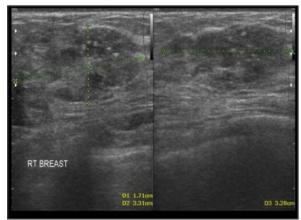

Image 6b

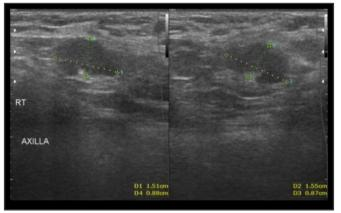

Image 6c

Image 6. BI-RADS 4 Lesion. Sonomammogram Revealed a Large Intramammary Mass Lesion with Speculated Margins and Speck of Calcification with Increased Vascularity with Axillary Lymph Nodes showing Loss of Fatty Hilum, However, the Lymph Nodes were Less than 2 cm in Length

#### DISCUSSION

Ultrasound is commonly used to diagnose benign lesions. The first known clinical use of breast ultrasound was reported in 1951 by Wild and Neal.<sup>(2)</sup> Since then, it's has been ever increasingly used modality for evaluation of breast lesions, both to detect subclinical disease (screening) as well as for lesion characterisation.<sup>(3)</sup>

Clinically, patients are referred for various symptoms like pain in breast, palpable mass, discharge from nipple as well as screening mammography abnormalities. An attempt has been made in this retrospective study to evaluate common breast lesions by ultrasound. Most cases found in this study were between BI-RADS 1 to BI-RADS 3 range with only one case of BI-RADS 4. Only one case showed a significant difference in sonographic finding and clinical symptom where sonography revealed BI-RADS 1 study and patient had blood-tinged nipple discharge. This patient had a normal MRI breast study. This finding needed further imaging studies for evaluating intraductal pathology at a tertiary level. BI-RADS 2 findings and less likely to be BI-RADS 3 lesions as described in the above results included fibroadenomas, fibrocystic disease, benign cyst, scars, focal fat inflammation and breast implants.

A solid mass with circumscribed margins, oval shape, and parallel orientation can be classified as probably benign (category 3).<sup>(4)</sup> BI-RADS category 3 is used for findings whose morphologic characteristics suggest that a lesion is probably benign. Fewer than 2% of lesions classified in this category should be malignant. It has been suggested that these masses maybe managed with periodic imaging surveillance and that stability at imaging for at least 2 years strongly indicates benignity.<sup>(5)</sup> Only one case of BI-RADS 4 and none BI-RADS 5 lesions were found. Fibroadenomas are commonly diagnosed. It occurs in approximately 10% of women.<sup>(6)</sup> In 25% of cases, fibroadenomas are nonpalpable and are diagnosed with mammography and ultrasound.<sup>(7)</sup> Fibroadenomas can be classified as simple or complex according to histological features.

Complex fibroadenomas differ from simple fibroadenomas because of the presence of cysts (3 mm), sclerosing adenosis, epithelial calcifications or papillary apocrine changes.<sup>(8)</sup> In our study, fibroadenoma was the second most common breast lesion accounting for 18 per cent of cases in females. In this series, all fibroadenomas were simple. The incidence of carcinoma within fibroadenomas is estimated as 0.1-0.3%.<sup>(9)</sup> The mean age of patients with carcinoma in FA has been reported as 42-44 years, ~20 years subsequent to the peak age of occurrence of fibroadenoma.<sup>(10,11)</sup> Complex fibroadenoma does not confer increased breast cancer risk beyond other established histologic characteristics.<sup>(12)</sup> Patients with benign proliferative disease in the parenchyma adjacent to the fibroadenoma had a relative risk of 3.88 (95 per cent confidence interval, 2.1 to 7.3).<sup>(13)</sup> Patients with a family history of breast cancer in whom complex fibroadenoma was diagnosed had a relative risk of 3.72 as compared with controls with a family history (95 per cent confidence interval, 1.4 to 10).(13,9)

Fibrocystic disease is a common, noncancerous condition that affects more than 50% of women.<sup>(14)</sup> These are most often diagnosed between the age of 20 and 40 with the peak before or at menopause.<sup>(15)</sup> In this study, fibrocystic disease was seen in 28 per cent of cases (simple cyst and multiple cysts accounting for 11 and 17 per cent, respectively). Fibrocystic disease is very rare in adolescence and even rare in male breasts. In our study, fibrocystic disease was seen in one male patient at the age of 15 years (Image 1). Ultrasound diagnosis of benign cysts avoided unnecessary biopsy procedures and overall reduction in medical costs. A followup is recommended complex cyst develops. Routine cytologic unless examination of all breast fluids is thus not recommended as a cost-effective practice.<sup>(16)</sup> These non-proliferative lesions have no increased risk of subsequent cancer except in patients with a strong family history of cancer.<sup>(17)</sup> Solid lesions in fibrocystic disease may need further evaluation by other imaging modalities like MRI.

Coexistence of fibroadenoma and fibrocystic disease (Image 2) can occur<sup>(18,19)</sup> as is noted in 8.8 per cent of cases in females in this study. Focal fat inflammation represents the early phase of fat necrosis<sup>(20)</sup> and was noted in 1.6 per cent of female patients in this study. In a study by Tan PH et al, fat necrosis was seen in 2.75% of all benign breast lesions.<sup>(21)</sup> These patients often have a history of trauma, radiation or surgery, although it can occur even in the absence of trauma. These lesions can resolve or progress to cystic degeneration. These findings can be easily demonstrated on ultrasound. However, at a very late stage in fat necrosis, calcification and fibrotic reactions can mimic malignancy unless the characteristic benign lucent-centered or coarse rim calcifications are seen.<sup>(20)</sup>

Mastitis and breast abscess were seen in 3 per cent of total cases (accounting for 14 per cent of breast lesions in males and only 2.4 per cent in females). Breast abscess is a serious complication of mastitis. Mastitis is a complication most often encountered in primiparous women and develops in 1%-24% of breastfeeding women.<sup>(22)</sup> Breast abscesses develop as a complication of mastitis in 5%-11% of cases.<sup>(23)</sup> Ultrasound can easily diagnose these lesions and follow up can be done. However, a non-resolving abscess after a course of antibiotics as well as in non-lactating patients and patients above 40 years of age should raise the suspicion of malignancy.<sup>(24)</sup> In this study, one male patient had mastitis with early abscess formation. Infectious complications also occur in men, although they are very rare.<sup>(25)</sup>

Pseudogynaecomastia was seen accounting for 28 per cent breast lesions among male patients in this study. Ultrasound shows the presence of lobular areas of adipose tissue that are homogeneously hypoechogenic and separated from one another by thin hyperechoic bands of fibrous tissue.<sup>(26)</sup>

Postoperative scar (Image 3) was noted accounting for 1.6 per cent of breast lesions in females in this study. These lesions appeared as an area of architectural distortion or speculated mass typically located at the patient's cutaneous scar site.(27) Ultrasound follow up can be easily performed to look to reduction in size or stability. Any increase in size should raise suspicion of malignant change. Duct ectasia was seen accounting for 1.6 per cent of breast lesions in female patients in this study. Normal ducts are seen as collapsed ducts or ducts measuring 1-2 mm in diameter. In ultrasound study of duct ectasia, the subareolar ducts appear dilated and fluid filled with inspissated secretions often seen within it.<sup>(29)</sup> Observation of particulate movement within is another diagnostic feature of duct ectasia.<sup>(28)</sup> Followup case of mastectomy accounted for 0.8 per cent of breast lesions in female patients in this study. There was no recurrence or residual mass lesion seen. Breast cancer recurrence rates for patients who undergo these newer procedures are comparable to those for patients who undergo Modified Radical Mastectomy (MRM) at about 1%-2% per year.(29,30,31)

There were breast implants seen in situ with no ultrasound evidence of rupture. Ultrasound can evaluate the mastectomy site for fluid collections, postoperative fibrosis, lymphadenopathy and cancer recurrence as well as implants. Intraductal papilloma (Image 4) accounting for 0.8 per cent of breast lesions in female patients in this study. It was seen as an intraductal polypoidal mass with a speck of calcification within a dilated duct close to the nipple. Typically, they are located within a few centimetres of the nipple and grow within the duct usually resulting in duct obstruction.<sup>(32)</sup> Minority of these solitary lesions are associated with malignancy.<sup>(33)</sup>

Breast implants accounted for 5.6 per cent of breast lesions in female patients (3.2 per cent were normal and 2.4 per cent were suspected/rupture) in this study. In this study, the findings of asymmetry of implants and loss of contour of the implant with history of trauma in some cases were suspicious for rupture on ultrasound. Irregular implant contour can be a sign of rupture, but is unreliable and peri-implant fluid collections is not a feature of rupture.<sup>(34)</sup> The most reliable sign of intracapsular rupture is the visualisation of multiple linear or curvilinear lines traversing through the interior of the implant at various levels termed the "stepladder" sign.(35) Small amounts of free silicone (silicone granulomas) mixed within the surrounding breast tissues give rise to the characteristic echoaenic "snowstorm" (statistically significant for extracapsular rupture, p ≤0.05 and the most sensitive and specific sign at the ultrasound.<sup>(36)</sup> This sign is the most reliable sign of extracapsular rupture.<sup>(37)</sup> Rupture can be suspected or diagnosed by ultrasound, although MRI is the best modality to rule out implant rupture. Screening MRI is advised to rule out asymptomatic implant rupture.<sup>(38)</sup>

Intramammary lymph nodes accounted for 5.6 per cent of breast lesions in female patients in this study. The lymph nodes were enlarged with loss of fatty hilum with loss of reniform outline, necrotic (Image 5) and calcified with no associated breast mass lesion. ILNs are by definition lymph nodes that are completely surrounded by breast tissue, a histologic feature that distinguishes them from low lying axillary and deep pectoral lymph nodes.<sup>(39)</sup> Benign aetiologies include regional inflammatory process, infectious diseases, rheumatoid arthritis and malignant aetiologies include metastatic breast cancer and lymphoma.<sup>(40)</sup> Highly symptomatic patient with bloodtinged discharge with negative ultrasound and MRI study accounted for 0.8 per cent of breast lesion in females in this study. This is a definite limitation of ultrasound to detect intraductal lesions where galactography is required for further evaluation. One BI-RADS 4 lesion (Image 6) was noted in female patient accounting for 0.8 per cent of breast lesions with an intramammary speculated hypoechoic mass with enlarged axillary lymph nodes. There was no BI-RADS 5 lesion seen in this case series.

Across several series of women with symptoms and normal US and mammography findings, 1118 (98.6%) of 1134 women did not have cancer.<sup>(41)</sup> Thereby, its role as definite screening for breast malignancy is limited. Other modalities are recommended over ultrasound as a first line of investigation.<sup>(42)</sup> Axillary lymph nodes accounted for 61 per cent of lesions in this entire case series (58 per cent benign, 2.2 per cent infectious and 0.7 per cent metastatic). Axillary lymph node can be easily picked up and assessed. Most of the lesions were BI-RADS 2. Only very few lymph nodes had BI-RADS 3 categorisation. One had findings of BI-RADS 4 and none BI-RADS 5. Thus, the commonly found axillary lymph nodes are less likely to have occult malignancy in it. This also does not affect clinical outcome as was noted in a study by NSABP B-32 where it was found that women diagnosed with early stage breast cancer with occult metastases in a clinically negative sentinel lymph node do almost as well as women without occult metastases.<sup>(43)</sup>

## CONCLUSION

Ultrasound is highly recommended for evaluation of benign breast diseases. It's a radiation free imaging modality. Most of the lesions seen in routine breast ultrasound are benign (BI-RADS 1 to 3) and can be followed up. Only in case of a history of breast cancer and suspicious lesions (BI-RADS 4 to 5), the patient can be referred to a higher level for better management. Also, this modality should be second line of investigation in screening for breast malignancy at primary level as the rate of detection of suspicious malignant (BI-RADS 4) lesion is less due to operator dependency and rare occurrence in general population, however, this needs further study with larger number recruited patients.

## Abbreviations

BI-RADS- Breast Imaging Reporting and Data System, MRImagnetic resonance imaging.

## ACKNOWLEDGEMENTS

The author is grateful to Dr. Swati Sharma for her suggestions in writing this manuscript.

## REFERENCES

- 1. Guray M, Sahin AA. Benign breast diseases: classification, diagnosis, and management. The Oncologist 2006;11(5):435-449.
- 2. Sabih D. Breast Ultrasonography. http://emedicine.medscape.com/article/1948269overview.
- 3. Dempsey PJ. The history of breast ultrasound. J Ultrasound Med 2004;23(7):887-894.
- American college of radiology. Illustrated breast imaging reporting and data system (BI-RADS): ultrasound. Reston, VA: American College of Radiology 2003.
- 5. Graf O, Helbich TH, Hopf G, et al. Probably benign breast masses at US: is follow-up an acceptable alternative to biopsy? Radiology 2007;244(1):87-93.
- Greenberg R, Skornick Y, Kaplan O, et al. Management of fibroadenomas. J Gen Intern Med 1998;13(9):13640-13643.
- El-Wakeel H, Umpleby HC. Systematic review of fibroadenoma as a risk factor for breast cancer. Breast 2003;12(5):302-307.
- 8. Limite G, Esposito E, Sollazzo V. Lobular intraepithelial neoplasia arising within breast fibroadenoma. BMC Research 2013;6:267.
- Stafyla V, Kotsifopoulos N, Grigoriades K, et al. Lobular carcinoma in situ of the breast within a fibroadenoma. A case report. Gynecol Oncol 2004;94(2):572-574.
- 10. Diaz NM, Palmer JO, McDivitt RW. Carcinoma arising within fibroadenomas of the breast. A clinicopathologic study of 105 patients. Am J Clin Pathol 1991;95(5):614-622.

- 11. Pick PW, Iossifides IA. Occurrence of breast carcinoma within a fibroadenoma. A review. Arch Pathol Lab Med 1984;108(7):590-594.
- 12. Nassar A, Visscher DW, Degnim AC, et al. Complex fibroadenoma and breast cancer risk: a mayo clinic benign breast disease cohort study. Breast Cancer Res Treat 2015;153(2):397-405.
- Dupont WD, Page DL, Parl FF, et al. Long-term risk of breast cancer in women with fibroadenoma. N Engl J Med 1994;331(1):10-15.
- 14. Wu C, Ray RM, Lin MG, et al. A case- control study of risk factors for fibrocystic breast conditions. Shanghai nutrition and breast disease study, China, 1995-2000. Am J Epidemiol 2004;160(10):945-960.
- 15. Czarniecki M, Nadrljanski MM. Fibrocystic change of the breast. 2016. Available from: https://radiopaedia.org/articles/fibrocystic-changeof-the-breast
- Ciatto S, Cariaggi P, Bulgaresi P. The value of routine cytologic examination of breast cyst fluids. Acta Cytol 1987;31(3):301-304.
- 17. Strauss JF, Barbieri RL. Yen and Jaffe's reproductive endocrinology. Physiology, pathophysiology and therapy. Part 2. Philadelphia: WB Saunders 2004:p. 660.
- Chinyama CN. Benign breast diseases: radiology pathology - risk assessment. Chapter 7. Berlin, Heidelberg: Springer-Verlag 2004:p. 7.
- Kanias GD. Trace element content in breasts with fibrocystic disease. In: Kucera J, Obrusnik I, Sabbioni E. Nuclear analytical methods in the life sciences. Humana Press 1994:269-270.
- 20. Upadhyaya VS. Mammographic and sonographic features of fat necrosis of the breast. Indian J Radiol Imaging 2013;23(4):366-372.
- 21. Tan PH, Lai LM, Carrington EV, et al. Fat necrosis of the breast-a review. Breast 2006;15(3):313-318.
- 22. Ulitzsch D, Nyman MK, Carlson RA. Breast abscess in lactating women: US-guided treatment. Radiology 2004;232(3):904-909.
- 23. Thomsen AC, Espersen T, Maigaard S. Course and treatment of milk stasis, noninfectious inflammation of the breast, and infectious mastitis in nursing women. Am J Obstet Gynecol 1984;149(5):492-495.
- 24. Distefano D, Belli P, Costantini M, et al. Breast abscess: radiological features and differential diagnosis from abscessual carcinoma. 2010.http://posterng.netkey.at/esr/viewing/index.ph p?module=viewing\_poster&task=viewsection&pi=10 0477&ti=319203&searchkey
- 25. Trop I, Dugas A, David J, et al. Breast abscesses: evidence-based algorithms for diagnosis, management, and follow-up. Radiographics 2011;31(6):1683-1699.
- 26. Draghi F, Tarantino CC, Madonia L, et al. Ultrasonography of the male breast. J Ultrasound 2011;14(3):122-129.

- 27. Provenzale JM, Nelson RC, Vinson EN. Breast imaging. Chapter 2. In: Duke radiology case review: imaging, differential diagnosis, and discussion. 2<sup>nd</sup> edn. Lippincott Williams & Wilkins 2011:p. 67.
- 28. Da Costa D, Taddese A, Cure ML, et al. Common and unusual diseases of the nipple-areolar complex. Radiographics 2007;27(Suppl 1):S65-77.
- 29. Howlader N, Noone AM, Krapcho M, et al. SEER cancer statistics review, 1975-2009 (vintage 2009 populations) Bethesda, MD: National Cancer Institute 2012. http://seer.cancer.gov/archive/csr/1975\_2009\_pops 09/
- 30. Warren Peled A, Foster RD, Stover AC, et al. Outcomes after total skin-sparing mastectomy and immediate reconstruction in 657 breasts. Ann Surg Oncol 2012;19(11):3402-3409.
- 31. Meretoja TJ, Rasia S, von Smitten KA, et al. Late results of skin-sparing mastectomy followed by immediate breast reconstruction. Br J Surg 2007;94(10):1220-1225.
- Kalisher L, Rickert RR, Sharo RJ. Solitary peripheral papilloma of the breast: a radiologic-pathologic correlation of a benign lesion that may mimic breast cancer on mammography. AJR Am J Roentgenol 1998;171(3):605-609.
- Ferris-James DM, Iuanow E, Mehta TS. Imaging approaches to diagnosis and management of common ductal abnormalities. Radiographics 2012;32(4):1009-1030.
- 34. Berg WA. Diagnosing breast implant rupture with MR imaging, US, and mammography. Radiographics 1993;13(6):1323-1336.

- 35. Caskey CI, Berg WA, Anderson ND, et al. Breast implant rupture: diagnosis with US. Radiology 1994;190(3):819-823.
- 36. Di Benedetto G, Cecchini S, Grassetti L, et al. Comparative study of breast implant rupture using mammography, sonography, and magnetic resonance imaging: correlation with surgical findings. Breast J 2008;14(6):532-537.
- 37. Yang N, Muradali D. The augmented breast: a pictorial review of the abnormal and unusual. AJR Am J Roentgenol 2011;196(4):W451-460.
- U.S. Food and Drug Administration. FDA update on the safety of silicone gel-filled breast implants. Silver Spring, Md: Center for Devices and Radiological Health 2011.
- 39. McSweeney MB, Egan RL. Prognosis of breast cancer related to intramammary lymph nodes. Recent Results Cancer Res 1984;90:166-172.
- Lee CH, Giurescu ME, Philpotts LE, et al. Clinical importance of unilaterally enlarging lymph nodes on otherwise normal mammograms. Radiology 1997;203(2):329-334.
- Berg WA, Blume JD, Cormack JB, et al. Operator dependence of physician-performed whole-breast US: lesion detection and characterization. Radiology 2006;241(2):355-365.
- Kopans DB. Sonography should not be used for breast cancer screening until its efficacy has been proven scientifically. AJR Am J Roentgenol 2004;182(2):489-491.
- Breast cancer cells in sentinel lymph node don't affect survival. 2011. http://www.breastcancer.org/researchnews/20110726.