# CRUSTED SCABIES IN A PATIENT WITH ACUTE LYMPHOCYTIC LEUKEMIA

Mamatha P<sup>1</sup>, Priya J. Talageri<sup>2</sup>, Nida<sup>3</sup>, Minakshi Barkakoty<sup>4</sup>, K. Hanumanthayya<sup>5</sup>

#### **HOW TO CITE THIS ARTICLE:**

Mamatha P, Priya J. Talageri, Nida, Minakshi Barkakoty, K. Hanumanthayya. "Crusted Scabies in a Patient with Acute Lymphocytic Leukemia". Journal of Evidence based Medicine and Healthcare; Volume 2, Issue 26, June 29, 2015; Page: 3966-3972.

**ABSTRACT:** A 17 years old male patient presented with diffuse, ill defined, hyperpigmented, scaly plaques on the body, for the past 15 days. Lesions were more over the groin and also on both elbows and wrists. Patient is a known case of acute lymphocytic leukaemia, diagnosed at the age of 13 years and has been on treatment ever since. A KOH (10%) mount of the scales showed the presence of sarcoptes scabiei and skin biopsy with haematoxylin and eosin showed fragments of mite in the excised skin.

**KEYWORDS:** Crusted scabies, Acute lymphocytic leukaemia.

**INTRODUCTION:** Crusted (Norwegian) scabies is caused by an infestation with Sarcoptes scabiei var. hominis in which the mite population is enormous and may number in the millions.<sup>1</sup> Crusted scabies is characterized by hyperkeratosis and crusting of the skin due to the profuse proliferation of mites resulting from an altered host response to the infestation.<sup>2</sup> Crusted scabies is more difficult to treat than ordinary scabies and may require repeated treatments with scabicides and sometimes the sequential use of several agents. Recommended treatments for scabies include benzyl benzoate, sulfiram, malathion, lindane, and permethrin.<sup>1</sup>

**CASE REPORT:** A 17 yrs old male patient presented with complaints of multiple, large discoloured, flaky lesions over the groin, both elbows and both wrists for 15 days. Scaly lesions started in the groin, rapidly progressed to involve the entire groin area, the elbows and wrists. Patient also complaints of itching over the lesions, which is more during the night time. It was initially mild degree but has increased in severity over the past 15 days. Patient is a known case of acute lymphocytic leukaemia, diagnosed 4 years ago at the age of 13 and has been on treatment ever since. At present patient is orally on;

- 1. Tab. Methotrexate 12.5 mg once a week.
- 2. Tab. Co-trimoxazole 400/80 three times a week.
- 3. Tab. 6 Mercaptopurine 50mg once a day.

Patient had no history of similar complaints in the past or being in contact with any person suffering from a similar condition. There is history of similar complaints in the family.

There were medium to large, diffuse, ill defined, poorly demarcated, hyperpigmented, hyperkeratotic, scaly plaques (Crusts) present over the entire groin and pelvic region, also over both the elbows and wrists, more on the flexor aspect. The scales were dry and loosely adherent to the underlying skin. Genitalia- scrotal skin was covered with similar plaques with lesser scaling. Excoriations were present. Oral cavity, hairs, nails and systemic examination was normal.

Blood sugars, liver function tests, renal function tests, lipid profile, urine analysis were within normal limits. No thyroid abnormality. Chest x-ray (PA) and ECG were normal. Lymphocytes were elevated.

KOH (10%) mount done with scales taken from the plaques showed the sarcoptes scabiei mite under 10x magnifications.

Skin biopsy with haematoxylin and eosin stain showed fragments of sarcoptes scabiei in epidermis. There is mild superficial and deep perivascular inflammatory mononuclear infiltrate; morphological features were consistent with crusted scabies.

**DISCUSSION:** Crusted scabies was described by Boeck and Danielssen among lepers in Norway in 1848.<sup>3</sup> It was named as Scabies Norvegi Boeki by von Hebra in 1862. This severe variant of scabies occurs as widespread hyperkeratotic crusted lesions and hence the name crusted scabies is preferred to the eponym of Norwegian scabies.<sup>4</sup> It is caused by Sarcoptes scabies and is usually associated with an underlying immunodeficiency state. Various cutaneous, neurologic and immunologic diseases have been described to predispose to crusted scabies [Table 1].<sup>2</sup> These include diseases that alter T cell function such as acquired immunodeficiency syndrome (AIDS), human T-lymphotropic virus 1 (HTLV1) infection, T cell lymphoma, and leukemia. It can also be seen in patients on treatment with immune suppressants and topical corticosteroids.<sup>5</sup>

#### Table 1: Disorders predisposing to crusted scabies

- Disorders with defective T cell response.
- AIDS.<sup>6</sup>
- T cell leukemia.<sup>7</sup>
- Lymphoma.<sup>8,9</sup>
- Organ transplantation.<sup>10</sup>
- Reduced sensation.
- Leprosy.<sup>11</sup>
- Neurological disorders.
- Tabes dorsalis.<sup>12</sup>
- Syringomyelia.<sup>12</sup>
- Parkinsons disease.<sup>13</sup>
- Physical debilitation.
- Critical illness.<sup>14</sup>
- Kwashiorkor.<sup>14</sup>
- Vitamin A deficiency.<sup>15</sup>
- Mental debilitation.
- Downs syndrome.<sup>16</sup>
- Senile dementia.<sup>17</sup>
- Mental retardation.<sup>17</sup>
- Other disorders.
- SLE.<sup>18</sup>
- Dermatomyositis.<sup>19</sup>
- Topical potent steroids.<sup>20</sup>
- Dystrophic epidermolysis bullosa.<sup>17</sup>
- Cutaneous vasculitis.<sup>21</sup>
- Diabetes mellitus.<sup>22</sup>

Crusted scabies has been reported in malignancies which alter T cell function, such as adult T cell leukemia/lymphoma.<sup>5,23</sup> As is the case in our patient who is suffering from acute lymphocytic leukemia and is also on chemotherapy for a prolonged period of 4 years.

Recently, T cell dysregulation and immunosuppression due to high-grade glioma has been described.<sup>24</sup> Moreover, Walton et al. have shown the role of cellular and humoral immunity in the pathogenesis of crusted scabies.<sup>25</sup>

The mite population in crusted scabies is enormous and may number in the millions. It is more difficult to treat than that of ordinary scabies. It is important to strictly isolate patients with crusted scabies as these patients can easily trigger an outbreak of scabies. The nails of the patients should be clipped and scabicidals should be applied as nails are the frequent source of relapse. The principles involved in the treatment of scabies are given in [Table 2].<sup>26</sup> Recommended treatments for scabies include benzyl benzoate, sulfiram, malathion, lindane, and permethrin.<sup>1</sup>

Our patient was treated with topical permethrin (5%) cream applied over the whole body, except scalp, face and mucosa, following a scrub bath at night. The cream was advised to be left on for 12 hours or overnight and then washed with luke warm water.

#### Table 2: Principles of treatment of crusted scabies

- Choose the suitable medication.
- Include a scabicidal and a keratolytic in the treatment.
- Multiple treatments may be required.
- Avoid under treatment.
- Treat all the contacts simultaneously.
- Give a detailed verbal and written instruction.
- Repeat skin scrapings 1 and 4 weeks after treatment.
- Launder underclothing and beddings.

The process was advised to be repeated after a week. Patient was also advised to use all clothing and bedding after washing in warm water, sun drying and ironing. The family members and close personnel were counselled and treated empirically for scabies (Blanket treatment).

We are reporting a case of crusted scabies in a patient of acute lymphocytic leukaemia on chemotherapy.

**CONCLUSION:** Crusted scabies is a highly contagious rare variant of scabies. Hence, it is not often thought of at the time of diagnosis. This case report aims at raising awareness of its possibility, especially in immune compromised individuals and how an early diagnosis confirmed by scrapings and biopsy can aid in appropriate treatment thus, preventing further spread of the disease or an epidemic in the hospital. Also, the case is reported for its rarity.

#### **REFERENCES:**

- 1. Aubin F, Humbert P. Ivermectin for crusted (Norwegian) scabies. N Engl. J. Med 1995 March; 335: 611-612.
- 2. Orkin M. Special forms of scabies. In: Scabies and Pediculosis. Orkin M, Maibach HI, Parish LC, and Schwartzman RM Editors. Philadelphia: Lippincott; 1977. p. 23-30.
- 3. Danielsen DG, Boeck W. Treatment of Leprosy or Greek Elephantiasis. Paris: JB Balliere; 1848.
- 4. Parish LC, Lomholt G. Crusted scabies alias Norwegian scabies. Int. J Dermatol 1976; 15: 747-748.
- 5. Roberts LJ, Huffam SE, Walton SF, Currie BJ. Crusted scabies: clinical and immunological findings in seventy-eight patients and a review of the literature. J Infect 2005; 50: 375–81.
- 6. Jucowics P, Ramon ME, Don PC, Stone RK, Bamji M. Norwegian scabies in an infant with acquired immunodeficiency syndrome. Arch Dermatol 1989; 125: 1670-1.
- 7. Meinking TL. Infestations. Current Problems in Dermatology 1999; 11: 80-103.
- 8. Mollison LC, Lo STH, Marning G. HTLV-1 and scabies in Australian aborigines (letter). Lancet 1993: 342: 1281-2.
- 9. del Giudice P, Sainte Marie D, Gérard Y, Couppié P, Pradinaud R. Is crusted (Norwegian) scabies a marker of adult T cell leukemia/ lymphoma in human T lymphotropic virus type I-seropositive patients? J Infect Dis 1997; 176: 1090-2.
- 10. Espy PD, Jolly HW Jr. Norwegian scabies: Occurrence in a patient undergoing immunosuppression. Arch Dermatol 1976; 112: 193-6.
- 11. Barbosa Júnior Ade A, Silva TM, Santos MI, Garrido Mde F, Patel BN, Cavalcanti M, et al. Coexistence of an unusual form of scabies and lepromatous leprosy. A case report. Pathol Res Pract 1996; 192: 88-90; discussion 91-3.
- 12. Paterson WD, Allen BR, Beveridge GW. Norwegian scabies during immunosuppressive therapy. Br Med J 1973; 4: 211-2.
- 13. Gogna NK, Lee KC, Howe DW. Norwegian scabies in Australian Aborigines. Med J Aust 1985; 142: 140-2.
- 14. Strobel M, Ball M, Moreira C, Fall M. Norwegian scabies and kwashiorkor. Ann Dermatol Venereol 1982; 109: 87-8.
- 15. Hissard R, Jacquet J, Villette O. Norwegian scabies and vitamin A. C R Hebd Seances Acad Sci. 1955; 241: 1003-5.
- 16. Dourmishev A, Miteva L, Mitev V, Pramatarov K, Schwartz RA. Cutaneous aspects of Down syndrome. Cutis 2000; 66: 420-4.
- 17. Van Der Wal VB, Van Voorst Vader PC, Mandema JM, Jonkman MF. Crusted (Norwegian) scabies in a patient with dystrophic epidermolysis bullosa. Br J Dermatol 1999; 141: 918-21.
- 18. Chutimunt N. Crusted scabies associated with systemic lupus erythematosus: Response to benzyl benzoate therapy. J Med Assoc Thai 1996; 79: 65-8.
- 19. Angelo C, Pedicelli C, Provini A, Annessi G, Zambruno G, Paradisi M. Successful treatment of Norwegian scabies with ivermectin in a patient with recessive dystrophic epidermolysis bullosa. Minerva Pediatr 2004; 56: 353-7.

- 20. Gladstone HB, Darmstadt GL. Crusted scabies in immunocompotent Child. Pediar Dermatol 2000; 17: 144-8.
- 21. Hay RJ. Norwegian scabies in a patient with a cutaneous vasculitis. Guys Hosp Rep 1974; 123: 177-85.
- 22. Yarbrough GK, Iriondo M. Diabetic patient with crusted plaques. Crusted (Norwegian) scabies. Arch Dermatol 1987; 123: 811-4.
- 23. Yonekura K, Kanekura T, Kanzaki T, Utsunomiya A. Crusted scabies in an adult Tcell leukemia/lymphoma patient successfully treated with oral ivermectin. J Dermatol 2006; 33: 139–41.
- 24. Learn CA, Fecci PE, Schmittling RJ, XieW, Karikari I, Mitchell DA, et al. Profiling of CD4+, CD8+, and CD4+ CD25+ CD45RO+ FoxP3+ T cells in patients with malignant glioma reveals differential expression of the immunologic transcriptome compared with T cells from healthy volunteers. Clin Cancer Res 2006; 12: 7306–15.
- 25. Walton SF, Beroukas D, Roberts-Thomson P, Currie BJ. New insights into disease pathogenesis in crusted (Norwegian) scabies: the skin immune response in crusted scabies. Br J Dermatol 2008; 158: 1247–55.
- 26. Karthikeyan K. Crusted scabies. Indian J Dermatol Venereol Leprol 2009; 75: 340-7.

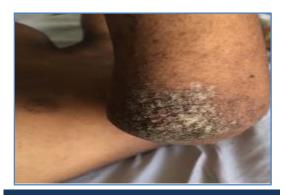

Hyperkeratotic crusted lesion over the extensor aspect of left elbow

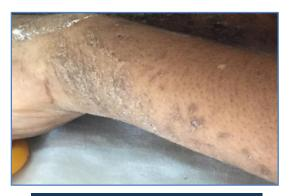

Scaly plagues over the wrist

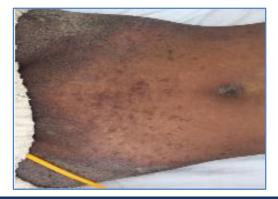

Crusted plaques and papules seen in and around the Umbilicus (Peri umbilical region) and in the pelvic

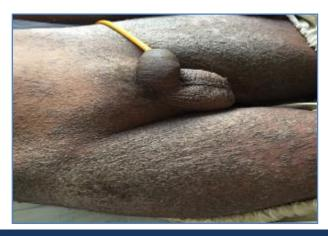

**Crusted plaques over the scrotum and groin areas** 



Adult female mite found in the skin scrapings

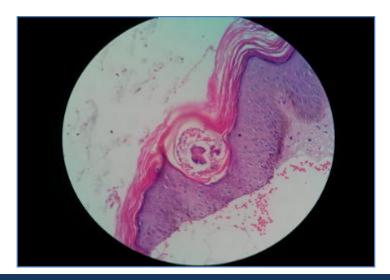

Fragments of mite and scabals are seen within the stratum corneum and superficial dermis shows perivascular infiltration by lymphocytes and eosinophils

#### **AUTHORS:**

- 1. Mamatha P.
- 2. Priya J. Talageri
- 3. Nida
- 4. Minakshi Barkakoty
- 5. K. Hanumanthayya

#### **PARTICULARS OF CONTRIBUTORS:**

- Senior Resident, Department of Dermatology, Vydehi Institute of Medical Sciences & Research Centre, Bangalore, India.
- 2. Assistant Professor, Department of Dermatology, Vydehi Institute of Medical Sciences & Research Centre, Bangalore, India.
- 3. Post Graduate Student, Department of Dermatology, Vydehi Institute of Medical Sciences & Research Centre, Bangalore, India.

- 4. Post Graduate Student, Department of Dermatology, Vydehi Institute of Medical Sciences & Research Centre, Bangalore, India.
- Professor & HOD, Department of Dermatology, Vydehi Institute of Medical Sciences & Research Centre, Bangalore, India.

# NAME ADDRESS EMAIL ID OF THE CORRESPONDING AUTHOR:

Dr. Mamatha P, Senior Resident, Department of Dermatology, VIMS & RC, Bangalore-560066. E-mail: nidaiqbalkhan@gmail.com

> Date of Submission: 20/06/2015. Date of Peer Review: 22/06/2015. Date of Acceptance: 25/06/2015. Date of Publishing: 29/06/2015.