# COHORT STUDY OF DISPLACED SUPRACONDYLAR FRACTURE TREATED IN TERTIARY CARE INSTITUTE IN PONDICHERY WITH RADIOLOGICAL ASSISTANCE WITH MEDIAL 'K' WIRE **FIRST FROM 2008-2016**

Aravindan Kalamegam<sup>1</sup>, Saravana Kumar Kadirvelu<sup>2</sup>, Bharath Narayanasamy<sup>3</sup>, Vignesh Ramaiyah Vaithilingam<sup>4</sup>

<sup>1</sup>Assistant Professor, Department of Orthopaedics, Aarupadai Veedu Medical College and Hospitals, Pondicherry. <sup>2</sup>Senior Resident, Department of Orthopaedics, Aarupadai Veedu Medical College and Hospitals, Pondicherry. <sup>3</sup>Associate Professor, Department of Orthopaedics, Aarupadai Veedu Medical College and Hospitals, Pondicherry. <sup>4</sup>Postgraduate Student, Department of Orthopaedics, Aarupadai Veedu Medical College and Hospitals, Pondicherry.

## ABSTRACT

## BACKGROUND

Supracondylar fracture in children when it is displaced, it is very difficult to reduce the fracture. That too after reduction, maintaining the reduction is very difficult. While reducing the fracture in closed reduction with lateral pinning first the result is not predictably good. Cross pinning will be giving mechanically stable fixation than lateral pinning alone. Lateral pinning alone imparts less rotational stability of fracture.

Our aim of study is to prevent rotational instability by putting medial pinning first by avoiding the ulnar nerve injury using radiological assistance followed by lateral pinning.

## MATERIALS AND METHODS

One hundred and six cases of displaced supracondylar fracture were included in study. The mean age of the patient was 7 yrs. (3-12 yrs.), the male and female patient ratio was 72:34 and left side was involved in 63 patients whereas right side in 43 patients. The most common mode of trauma was fall from height on outstretched hand with elbow in extension. All the 106 patients were consecutively admitted. Patient had extension type of injury with 63 patients had Gartland type III fracture and 43 had Gartland type II fracture. Posteromedial displacement was noted in 63 patients whereas posterolateral displacement noted in 43 patients. In all cases, medial K wire was first inserted after closed reduction, then after stabilising the fractured rotation using image guidance. Lateral K-wire was removed on 3 weeks (21 days) and follow up was done at 6 weeks and 12 weeks when they were evaluated according to Flynn's criteria.

## RESULTS

Results were graded according to Flynn's criteria.

## CONCLUSION

Medial K wire technique provides stable fixation and rotational stability has been correlated according to this technique.

## **KEYWORDS**

Displaced Type III Supracondylar Fracture, Medial K-Wire, Teardrop, Lateral Pinning, No Ulnar Nerve Palsy, Rotational Instability, Radiological Examination.

HOW TO CITE THIS ARTICLE: Kalamegam A, Kadirvelu SK, Narayanasamy B, et al. Cohort study of displaced supracondylar fracture treated in tertiary care institute in Pondicherry with radiological assistance with medial 'K' wire first from 2008-2016. J. Evid. Based Med. Healthc. 2017; 4(80), 4737-4742. DOI: 10.18410/jebmh/2017/946

## BACKGROUND

Supracondylar humerus fracture is a common fracture in children. This injury accounts for 60% of all fractures around the elbow joint<sup>1-2</sup> and represent 3% of all fractures in children.3,4

Displaced supracondylar fractures of humerus have always presented as challenge in their management. Many

Financial or Other, Competing Interest: None. Submission 21-08-2017, Peer Review 26-08-2017, Acceptance 09-09-2017, Published 05-10-2017. Corresponding Author: Dr. Aravindan Kalamegam, Assistant Professor, Department of Orthopaedics, Aarupadai Veedu Medical College and Hospitals, Pondicherry. E-mail: aravindank9@gmail.com DOI: 10.18410/jebmh/2017/946

mode of treatment are described for treating displaced supracondylar fracture like closed reduction and plaster cast application, Dunlop's skin traction, skeletal traction, closed reduction, percutaneous pinning in lateral epicondyle, cross pinning displaced fracture with arterial injury, open reduction<sup>5-7</sup> with initial first K-wire medially after reducing the fracture and then lateral pinning. Treatment of this displaced supracondylar fracture is combined with many complications including Volkmann's ischaemic contracture, nerve injury, arterial injury, myositis ossificans and cubits varus deformity.<sup>8-9</sup> The purpose of the study is to evaluate the role of closed/open reduction and medial first K-wire, then with lateral K wire pinning in displaced supracondylar fracture humerus.



## AIMS AND OBJECTIVES

To determine the functional outcome of fracture supracondylar in children treated with putting medial K-wire 1<sup>st</sup> with radiological imaging.

In a prospective study, closed/open reduction and medial K-wire first with cross pinning for 106 displaced supracondylar fractures of the humerus was performed in our institute. The indication for crossed fixation was Gartland grade II and grade III displaced fractures. Out of the total 106, 63 were grade III and 43 were grade II. The usual cause was fall on outstretched hand while playing. Fracture older than 2 weeks were not included. There were 72 males and 34 females. The age of the patient ranged from 2 to 12 years (mean age 7.5 (8)) left elbow was involved in 63 and right side in 43 and 72 had posteromedial displacement, 34 had posterolateral displacement. There is no associated injury. Complication was absent/feeble pulse in 6 cases. Impending compartment syndrome in 30 cases.

Under supraclavicular block/general anaesthesia with the elbow in flexion and forearm in supination and external rotation elbow pulled mildly backwards with thumb with varus/valgus push fracture was reduced and checked under fluoroscopy. The angulations, rotational instability and displacement were corrected during entire procedure. The radial pulse was observed at regular interval. Radiological assessment of reduction was done by calculating Bowman's angle.<sup>10</sup>

The reduction was clinico-radiologically acceptable. The assistant held the elbow in the same reduced position and K-wire (1.0 to 2.0 mm) were passed from the medial epicondyle at an angle of 35-45° to the sagittal plane of the humerus and 100° posterior to coronal plane of humerus. The pin thus passed through the distal fragment to engage the cortex of the fracture line. The lateral pin was inserted in lateral epicondyle in same manner. The pin should cross each other 1.5-2 cm above the fracture line.<sup>11,12</sup> The ulnar nerve in the ulnar grove is easily avoided. We have not encountered a single ulnar nerve injury till now. Final reduction pin placement was checked by both AP and lateral view with the C-arm image intensifier control. The pins were cutoff subcutaneously and clinical assessment was done by amount of flexion possible after saline irrigation wound was closed subcutaneously and skin was sutured. After dressing above elbow POP slab support was given and immediate postoperative check radiography was obtained. All patients received preoperative prophylactic antibiotics.13,14 The patients were discharged on third postoperative day and patients were asked to come for review in following week. First time, seventh day; second time, 15th day; third time on 21st day; fourth visit on 28th day; fifth visit on 35th day and sixth visit on 42<sup>nd</sup> day. On 22 day, K-wire was removed and radiological examination was done on 3rd, 4th and final visit of 12<sup>th</sup> month.

The following information were recorded-

- 1. Passive range of elbow motion (flexion/extension, supination/pronation).
- 2. Loss of range of elbow motion.

- 3. Carrying angle of both sides.
- 4. Baumann's angle.
- 5. Difference in Baumann's angle between the radiography at immediate postoperative and at 3 months followup visit.

Results were assessed to Flynn's criteria.<sup>6</sup> In Flynn's criteria, patients are evaluated according to the functional and cosmetic factors, loss of flexion or extension clinically and any deviation of carrying angle radiologically.

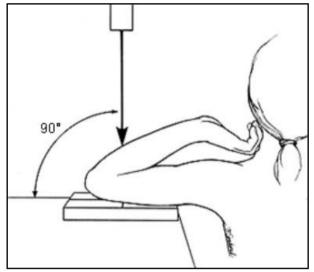

Figure 1. X-Ray Jone's View has been taken

#### **Inclusion Criteria**

- Displaced supracondylar fractures in children.
- Age 3 years to 12 years.

#### **Exclusion Criteria**

- Age <3 years and >12 years.
- Associated fracture in humerus.
- Patients lost followup.

#### RESULTS

The study was conducted in Aarupadai Veedu Medical College and Hospital from January 2008 - December 2016 in Department of Orthopaedics. In paediatric, supracondylar fracture of humerus with 106 patients treated with closed/open reduction with image intensifier putting medial  $1^{st}$  K-wire.

In this method, treating the supracondylar fracture, we achieved anatomical reduction and alignment in all the cases. There were no ulna nerve injury. Forty four (41.50%) patient regained full range of movement within 6-8 weeks of pin removal. There is no cubitus varus deformity seen in this series. Postoperative Baumann's angle was 15.50 (range 10 degrees to 22 degrees); 32 patients (30.19%) showed good result and 30 patients (28.31%) showed fair result. 30 patients came with impending compartment syndrome and they also had mild restriction of flexion and extension, but no loss of supination and pronation. No one had ulna nerve injury,<sup>15</sup> one median nerve injury has been reported and he didn't recover after long time follow up and six patient's had

brachial arterial injury and all underwent exploration and it has been repaired after exploration, 10 patients had superficially pin tract infection and one patient had it for long time with long time antibiotic treatment, the infection subsided. No myositis ossificans has been reported. Based on Flynn's criteria, 44 (41.50%) had excellent result, 32 (30.19%) had good result and 30 (28.31%) had fair result. We did not have any poor result so far.<sup>6</sup>

Gartland Type	Percentage	
Туре 3	59.44	
Type 2	40.56	
Table 1. Classification of Supracondylar Fracture		

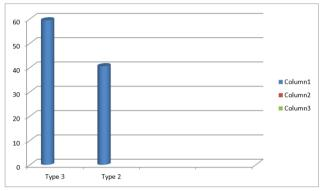

Chart 1. Classification of Supracondylar Fracture Showing Type-2 and Type-3

Supracondylar Type 3	Percentage			
Male patient	67.92			
Female patient	32.08			
Table 2. Male and Female Ratio				

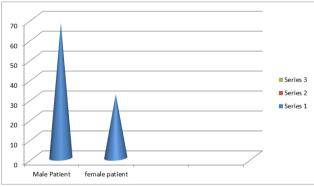

Chart 2. Male and Female Ratio

## With Complication

Complication	Percentage			
Median nerve palsy	1.06			
Arterial injury	7.42			
Superficial skin infection	10.6			
Table 3. Complication of Fractures				

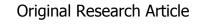

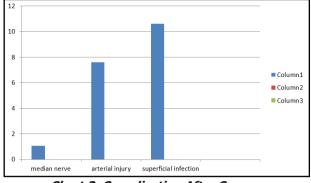

Chart 3. Complication After Surgery

Gartland Grade	Excellent	Good	Fair	Poor		
Displaced supracondylar fracture, both type 2 and 3	44 (41.50)	32 (30.19)	30 (28.31)	0		
Cosmetic and functional outcome	0-5	6-10	11-15	>15		
Table 4. Flynn's Criteria of Analysing the Result of						

Corrected Supracondylar Fracture Humerus

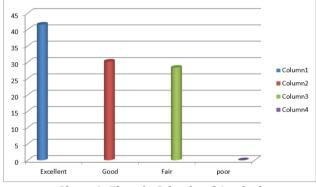

Chart 4. Flynn's Criteria of Analysis Supracondylar Fracture Results

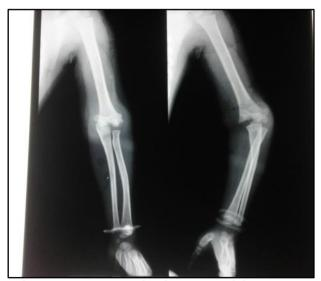

Figure 2. Type 3 Gartland Supracondylar Fracture



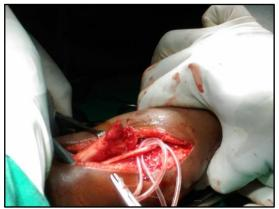

Figure 3. Open Reduction of Type 3 Supracondylar Fracture Humerus

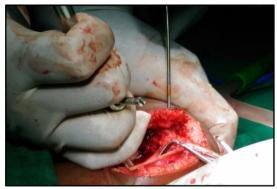

Figure 4. Inserting Medial First K-Wire



Figure 5. C-Arm Picture of Inserting K-Wire



Figure 6. Patient Came for Review after Full Union



Figure 7. Extension of Elbow



Figure 8. Flexion of the Elbow

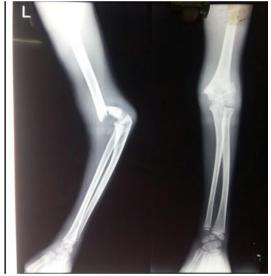

Figure 9. Grade 3 Supracondylar Fracture Humerus

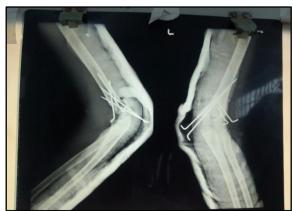

Figure 10. Postoperative X-Ray after Closed Reduction

## DISCUSSION

Managing Gartland type 3 supracondylar fracture is a challenging task. In that, there is no single technique is suitable for all type of fracture. There is no particular timing for surgery, approach for open reduction and configuration of fixation wires.<sup>14</sup> Closed reduction and percutaneous K-wire fixation is the preferred treatment through lateral pinning, but we are manipulating the fracture and reducing with the help of image intensifier using teardrop in medial epicondyle of elbow. Percutaneous K-wire has been inserted in medial epicondyle.

In case of impending compartment syndrome, we tried open reduction and fixation with K-wire through medial approach, it has been accepted.

Although, surgical treatment creates risk of infection, the improved outcome (as per (Flynn's criteria)) and decreased risk of neurovascular complication outweigh the risk.<sup>16</sup> It is safe procedure giving good result.<sup>17,10</sup> Weiland reported higher incidence of cubitus varus<sup>18,19,20</sup> with the use of lateral approach. Direct visualisation of ulnar nerve throughout the length of incision eliminates the chance of iatrogenic injury. Anatomical reduction reduce the chance of malunion (cubitus varus deformity). Decompression of haematoma reduces the risk of compartment syndrome.<sup>21</sup> In case of closed reduction using teardrop sign in the elbow and palpate the ulnar nerve. Then, percutaneously K-wire has been inserted in medial epicondyle by this method injury to ulnar nerve has been avoided.<sup>22</sup>

In our study, medial pinning done in percutaneous fashion using radiological image intensifier taking teardrop of the elbow as a marker for inserting the pin. Fracture was reduced by giving traction in extension and externally rotating the distal fragment with countertraction at arm and fracture site is given compression by thumb and moulded. Then two k-wires inserted on each side i.e. medial and lateral. An immediate check x-ray was taken and at every visit of patient during followup.

Late presentation were seen in this study and patient presented with impending compartment syndrome. We have reported 30 cases of late presentation and they had reduction of range of motion. Average delay for these cases was 2-5 days and mean delay being 3.3 days. In our study one patient had median nerve palsy and six patient had feeble pulse and underwent exploration, but all the six patients didn't have any arterial injury and 10 patients had superficial pin tract infection, which was cured by antibiotic treatment.<sup>23,24</sup>

## CONCLUSION

We conclude the primary operative management of the displaced Gartland's type 2 and type 3 supracondylar fracture of the humerus in children using medial K-wire 1<sup>st</sup> pinning is relatively good and uncomplicated technique. This approach prevents external rotation and cubitus varus deformity. Radiologically, teardrop sign in medial epicondyle of humerus guides us for proper insertion of pin inside medial epicondyle. We have not appreciated any ulna nerve injury. Anatomical and cosmetic results are good in case of

open reduction wound will be in medial side, so the wound won't be visible to others. This approach is mainly used to avoid rotational instability.

## REFERENCES

- Pretell-Mazzini J, Rodriguez Martin J, Aunon-Martin I, et al. Controversial topics in the management of displaced supracondylar humerus fractures in children. Strategies Trauma limb Recontr 2011;6(2):43-50.
- [2] Aktekin CN, Toprak A, Ozturk AM, et al. Open reduction via posterior triceps sparing approach in comparison with closed treatment of posteromedial displaced Gartland type III supracondylar humerus fractures. J Pediatr Orthop Br 2008;17(4):171-178.
- [3] Arino VL, Lluch EE, Ramirez AM. Percutaneous fixation of supracondylar fracture of the humerus in children. J Bone Joint Surg 1977;59(7):914-916.
- [4] Otsuka NY, Kasser JR. Supracondylar fracture of the humerus in children. J Am Acad Orthop Surg 1997;5(1):19-26.
- [5] Gartland JJ. Management of supracondylar fractures of the humerus in children. Surg Gynecol Obstetric 1959;109(2):145-154.
- [6] Flynn JC, Matthews JG, Benoit RL. Blind pinning of displaced supracondylar fractures of the humerus in children. Sixteen years' experience with long term, follow-up. J Bone Joint Surg Am 1974;56(2):263-272.
- [7] Mostafavi HR, Spero C. Crossed pin fixation of displaced supracondylar humerus fractures fracture in children. Clin Orthop 2000;(376):56-61.
- [8] Kumar R, Malhotra R. Medial approach for operative treatment of the widely displaced supracondylar fracture of the humerus in children. J Orthop Surg 2000;8(2):13-18.
- [9] Weiland AJ, Meyer S, Tolo VT, et al. Surgical treatment of displaced supracondylar fracture of the humerus in children. Analysis of fifty two cases followed for five to fifteen years. J Bone Joint Surg Am 1978;60(5):657-661.
- [10] Kishore M. New pediatric supracondylar humerus fractures CPG. J Am Acad Orthop Surg 2014;8:6.
- [11] Shifrin PG, Gehring HW, Iglesias LJ. Open reduction and internal fixation of displaced supracondylar fractures of the humerus in children. Orthop Clin North Am 1976;7(3):573-581.
- [12] Mazda K, Boggione C, Fitoussi F, et al. Systematic pinning of displaced extension-type supracondylar fractures of the humerus in children. A prospective study of 116 consecutive patients. J Bone Joint Surg Br 2001;83:888-893.
- [13] Abdullah E, Afsar TO, Melih G. Comparison between the lateral and medial approaches in terms of functional and cosmetic results in the surgical treatment of type III supracondylar humeral fractures in children. Acta Orthop Traumatol Turc 2005;39(3):199-204.

- [14] Mangwani J, Nadarajah R, Paterson JMH. Supracondylar humeral fractures in children: ten years' experience in a teaching hospital. J Bone Joint Surg Br 2006;88(3):362-365.
- [15] Wind WM, Schwend RM, Armstrong DC. Predicting ulnar nerve location in pinning of supracondylar humerus fractures. J Pediatr Orthop 2002;22(4):444-447.
- [16] Shaw BA, Kasser JR, Emans JB. Management of vascular injuries in displaced supracondylar humerus fractures without arteriography. J Orthop Trauma 1990;4(1):25-29.
- [17] Ramsey RH, Gruz J. Immediate open reduction and internal fixation of severely displaced supracondylar fracture of the humerus in children. Clin Orthop 1973;90:130-132.
- [18] Smith L. Deformity following supracondylar fracture of the humerus. J Bone Joint Surg Am 1960;42(2):235-252.
- [19] Labelle H, Bunnell WP, Duhaime M, et al. Cubitus varus deformity following supracondylar fracture of

the humerus in children. J Pediatr Orthop 1982;2(5):539-546.

- [20] Peter W. Supracondylar fractures of the humerus. Assessment of cubitus varus by the Baumann angle. J Bone Joint Surg Br 1986;68(5):755-757.
- [21] Gruber MA, Hudson OC. Supracondylar fracture of the humerus in childhood. J Bone Joint Surg Am 1964;46(6):1245-1252.
- [22] Karapinar L, Ozturk H, Altay T, et al. Closed reduction and percutaneous pinning with three Kirschner wires in children with type III displaced supracondylar fractures of the humerus. Acta Orthop Traumatol Turc 2005;39:23-29.
- [23] Royce RO, Dutkowsky JP, Kanser JR, et al. Neurologic complications after K-wire fixation of supracondylar humerus fracture in children. J Pediatr Orthop 1991;11(2):191-194.
- [24] Lyons JP, Ashley E, Hoffer MM. Ulnar nerve palsies after percutaneous cross-pinning of supracondylar fracture in children's elbow. J Pediatr Orthop 1998;18(1):43-45.