ASYMMETRICAL BILATERAL HIP DISLOCATION WITH SEGMENTAL FRACTURE FEMUR: AN UNUSUAL CASE REPORT AND LITERATURE REVIEW

Ramesh R¹, Tarun Agarwal², Vamsi Krishna Reddy D³

HOW TO CITE THIS ARTICLE:

Ramesh R, Tarun Agarwal, Vamsi Krishna Reddy D. "Asymmetrical Bilateral Hip Dislocation with Segmental Fracture Femur: an Unusual Case Report and Literature Review". Journal of Evidence based Medicine and Healthcare; Volume 2, Issue 4, January 26, 2015; Page: 401-408.

ABSTRACT: Bilateral traumatic hip dislocation is rarely seen. A unique case is presented, consisting of asymmetric bilateral hip dislocation with associated segmental fracture femur, resulting from fall from bus. This case represents an unusual, severe combination of injuries resulting from the fall from bus under influence of alcohol. Traumatic hip dislocation represents a true orthopaedic emergency. Given the severity of associated complications, every effort should be made to ensure prompt diagnosis and immediate therapy. We report our experience in the management of this complex injury pattern and review the pertinent literature on this subject. Keywords: Bilateral hip dislocation, Asymmetric hip dislocation, Segmental femur fracture, Closed reduction, Fall from bus.

INTRODUCTION: Hip dislocation occurs infrequently and almost always after traumatic injury. It accounts for 2 TO 5% of all dislocation. (1,2) 85 to 90% are posterior dislocation. (3) Bilateral traumatic dislocation is a rare injury but 55 such cases have been reported in literature. Asymmetric bilateral hip dislocation is even rarer injury, with only 16 cases reported in English literature. (2,4,5,6,7,8,9,10,11,12,13,14,15,16,17,18)

We report a unique case, simultaneous bilateral asymmetric dislocation with segmental fracture of femur caused by fall from bus. Only two cases of bilateral asymmetric hip dislocation with associated femur fracture have been reported, however there is no case of asymmetric bilateral hip dislocation associated with segmental fracture of femur in the English literature. Considering mode of trauma, nowhere among previous reports, fall from bus as a cause of injury has been described.

CASE REPORT: A 60 year old male who was weighing around 120kg was admitted to our centre after fall from bus. He was standing next to door and fell down under influence of alcohol. Other than history of alcoholism, he had no history of past pelvic trauma, hip abnormality or ligamentous laxity. The patient arrived within 2 hours of injury and was slightly disoriented with smell of alcohol. There was no history suggestive of head injury.

He was found to be hemodynamically stable with a Glasgow coma scale of 15 during initial evaluation. Chest, abdominal examination was normal and pelvis was found stable on compression. Multiple extremity abrasions were present and there were obvious deformities of both lower extremities and deformity of right thigh indicating femoral fracture. His left hip was abducted, flexed and externally rotated while his right hip was in flexion, adduction and internal rotation. There was gross swelling, tenderness of right thigh with crepitus, abnormal mobility at

two sites; one at upper 3rd of thigh and another at lower 3rd of thigh. There was no distal neuro vascular deficit in either of lower limbs. (Figure-1)

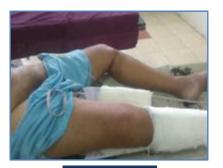

Figure 1

After initial resuscitation, radiographs revealed anterior - inferior dislocation of left hip and posterior dislocation of right hip with segmental fracture of right femur. (Figure-2)

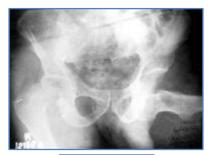

Figure 2

There were two transverse fracture lines, one at upper 3rd - mid 3rd junction and second fracture line at distal 3rd of femur.(Figure-3)

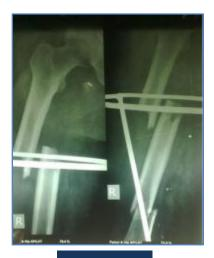

Figure 3

Immediate manipulative reduction of both hips was carried out in operating room under general anaesthesia. Reduction manoeuvre was painstaking as patient was overweight. Reduction of right hip was further difficult due to loss of leverage because of femoral fracture but manipulative reduction could be achieved by passing Steinmann pin in femoral shaft proximal to fracture line and applying manual traction through Steinmann pin. Post reduction check xray showed both hip in reduced position. (Figure-4)

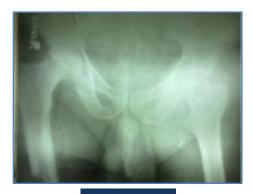

Figure 4

Post reduction CT didn't show any concomitant acetabular fracture or intra articular bony fragment. (Figure 5 & 6).

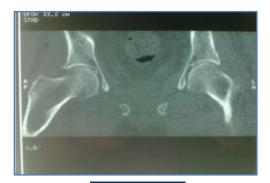

Figure 5

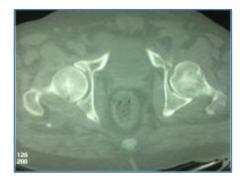

Figure 6

Skin traction was applied on both the sides. Patient was evaluated and battery of other investigations (ECG, hematology and biochemistry) was performed. Patient suffered from delirium for next few days, for which help of psychiatry service was sought. He was diagnosed to be having alcohol withdrawal, for which he was given drugs and all features of withdrawal subsided in one week.

Once his general condition improved, patient was again taken to operating room on post injury day 10 and closed reduction and internal fixation of segmental femoral shaft fracture was performed with placement of anterograde intra medullary nail. (Figure 7 & 8)

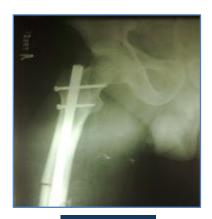

Figure 7

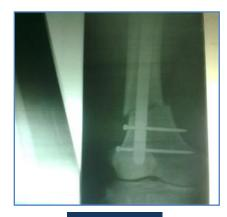

Figure 8

Skin traction was applied on both lower limb for 6weeks and patient was shifted to rehabilitation facility. During this period the patient remained non-ambulatory, so DVT prophylaxis was added. He did knee mobilisation exercises / isometric quadriceps exercises for 6 weeks. The patient was allowed to bear full weight on left side and partial weight on right side after 6 weeks and was made ambulatory with crutches. Full weight bearing on right side was delayed until 12 weeks.

One year after the injury patient had full range of pain free movement at both hip and knee joints without any radiographic evidence of avascular necrosis in either femoral head. Due to financial constraint, patient didn't consent to an MRI of the hips to evaluate any change of AVN.

DISCUSSION: Traumatic hip dislocation comprises about 2to5% of all dislocations (3). Bilateral hip dislocation is a rare injury, the incidence being 1.25% of all hip dislocations and about 0.025 – 0.05% of all dislocations.^(3,15) Asymmetric bilateral dislocation is very uncommon with only few case report.^(2,4,5,6,7,8,9,10,11,12,13,14,15,16,17,18) Concomitant femoral shaft fracture in such asymmetric dislocation are very rare with only 2 cases previously reported (8,16). Segmental femoral fracture as seen in this case, is first to be described to the best of our knowledge. All previously reported cases have motor vehicle accident as most common mode of trauma as seen in 13 out of 15 case reports. One patient had fall from height and another patient sustained injury during plane crash.^(2,4,5,6,7,8,9,10,11,12,13,14,15,16,17,18) In our case unique mode of trauma was fall from bus under influence of alcohol which has not been reported previously.

Hip dislocation resulting from high energy trauma. For bilateral asymmetric hip dislocation to occur, forces must be applied in two different directions simultaneously, which results in one hip dislocation posteriorly and one anteriorly.^(1,2)

Posterior wall acetabular fracture and knee injuries are frequent with posterior hip dislocation. (15) Fracture of the acetabulum are uncommon with anterior – inferior hip dislocations, but impaction fracture of femoral head is often present. (20) Central dislocation represents a

fracture of acetabulum with protrusion of hip into pelvis. $^{(3)}$ Fracture of femoral shaft may also occur in association with hip dislocation. $^{(8,16)}$

Screening pelvic radiographs in all polytrauma patients and in patients with clinical findings of hip dislocation should be performed in the initial evaluation. Posterior hip dislocation may initially go unrecognised in the setting of acetabular fractures, particularly with transverse and T type fractures. Judet or lateral views may allow early recognition and treatment of the dislocation in this setting as acetabular reconstruction may be delayed. (20,21) In patients with uncomplicated dislocations, clinical assessment and standard radiographs may constitute a satisfactory evaluation. (22)

CT is usually not necessary prior to reduction, as it delays reduction and is frequently unnecessary for initial management. CT is initially useful when closed reduction fails or in patients with multiple injuries in whom Judet views is technically difficult. CT is very important in the planning of definitive surgery for complex acetabular fractures, the evaluation for intra articular osteo chondral fragments, and in the assessment of pelvic hematoma. (20,21,23)

Early diagnosis and reduction of dislocation hip is essential, as the risk of AVN of femoral head may be affected by the time elapsed prior to reduction of the hip. The current recommendations are for reduction within 6 hours which has been termed as golden time. (23,24,25,26,27) AVN has been reported in 6 to 27 percent of patients after hip dislocation. In one series AVN occurred in 5 % of hip dislocations reduced within 6 hours, in 8% of hips reduced after 6-24 hours, and in 16% cases reduced on 2nd or 3rd day. AVN has been reported to occur in 7.5% of posterior hip dislocations, 1.5% of anterior dislocations and 1.6% of central dislocations.

Post traumatic arthritis is a frequent complication of hip dislocation, reported to occur in 16% of uncomplicated hip dislocations and in up to 88% of patients with severe acetabular fractures. (22,30,31) Factors associated with development of arthritis include non-congruent reduction, acetabular fractures, femoral fractures (impaction or trans chondral fractures), time delay between injury and reduction, and osteonecrosis. (22)

Neuro vascular injuries may accompany hip dislocation. Injury to femoral neuro vasculature rarely occurs as a result of anterior dislocation. The sciatic nerve is the most commonly injured nerve with 10% association with posterior dislocation of hip in adult, the peroneal branch is most commonly affected. Reduction of the femoral head and displaced fracture fragments is important in treatment, as is early rehabilitation approximately.

This case presented represents an unusual, severe combination of injuries resulting from severe trauma. These kind of injuries require careful trauma evaluation to rule out concomitant injuries, early reduction within 6 hrs and close follow up, including CT scan and MRI.As the incidence of high velocity road accident is increasing in the absence of stringent enforcement of road safety rules, especially in third world countries, such rare injury may not remain so uncommon in near future. Given the severity of associated complications, every effort should be made to ensure prompt diagnosis and therapy. It is also essential to educate the patient for evidence and possibilities of osteonecrosis and post traumatic arthritis.

CONSENT: Written informed consent was obtained from the patient for publication of this case report and accompanying images. A copy of the written consent is available for review by the editor in chief of the journal.

REFERENCES:

- 1. Ashraf T, Iraqi AA (2001) Bilateral anterior and posterior traumatic hip dislocation. J Orthop Trauma 15: 367–368.
- 2. Dudkiewicz I, Salai M, Horowitz S, Chechik A (2000) Bilateral asymmetric traumatic dislocation of the hip joints. J Trauma 49: 336–338.
- 3. Phillips A. Konchwalla A (2000) the pathologic features and mechanism of traumatic dislocation of the hip. Clin Orthop Rel Res. 377: 7–10.
- 4. Lam F, Walczak J, Franklin A (2001) Traumatic asymmetrical bilateral hip dislocation in an adult. Emerg Med J 18: 506–507.
- 5. Agarwal S, Singh GK, Jain UK, Jyoti G (2000) Simultaneous anterior and posterior traumatic dislocation of the hip. A case report with review of the literature. Arch Orthop Trauma Surg 120: 236–238.
- 6. Martinez AA, Gracia F, Rodrigo J (2000) Asymmetrical bilateral traumatic hip dislocation with ipsilateral acetabular fracture. J Orthop Sci 5: 307–309.
- 7. Loupasis G, Morris EW (1998) Asymmetric bilateral traumatic hip dislocation. Arch Orthop Trauma Surg 118: 179–180.
- 8. Maqsood M, Walker AP (1996) Asymmetrical bilateral traumatic hip dislocation with ipsilateral fracture of the femoral shaft. Injury 27: 521–522.
- 9. Shukla PC, Cooke SE, Pollack CV Jr, Kolb JC (1993) Simultaneous asymmetric bilateral traumatic hip dislocation. Ann Emerg Med 22: 1768–1771.
- 10. Bansal VP, Mehta S (1991) Bilateral hip dislocation: one anteriorly, one posteriorly. J Orthop Trauma 5: 86–88.
- 11. Gittins ME, Serif LW (1991) Bilateral traumatic anterior/posterior dislocations of the hip joints: case report. J Trauma 31: 1689–1692
- 12. Hill RJ, Chmell S (1990) contralateral anterior/posterior traumatic hip dislocations. Orthopedics 13: 87–887.
- 13. Sinha SN (1985) Simultaneous anterior and posterior dislocation of the hip joints. J Trauma 25: 269–270.
- 14. Civil ID, Tapsell PW (1981) Simultaneous anterior and posterior bilateral traumatic dislocation of the hips: a case report. Aust N Z J Surg 51: 542–544.
- 15. Kaleli T, Alyuz N (1998) Bilateral traumatic dislocation of the hip: simultaneously one hip anterior and the other posterior. Arch Orthop Trauma Surg 117: 479–480.
- 16. kundu ZS, Mittal R, Sangwan SS, Sharma A (2003) Simultaneous asymmetric bilateral hip dislocation with unilateral fracture of the femur-peculiar mode of trauma in a case. Eur J Orthop Surg Traumatol 13: 255-7.
- 17. Bilsel K, Alpan B, Ugutmen E, Ozkan k (2009) bilateral simultaneous traumatic hip dislocation in opposite directions: A case report. Acta Orthop. Belg.75, 270-272.

- 18. Sanders S, Tejwani NC. Asymmetric bilateral hip dislocation after motor vehicle accident: a case study and review of the literature. Bull NYU hosp Jt dis.[serial online] 1998 dec.(Cited1998.Dec.1); 1 (1): [1 screen]Available from: URL:http://www/thefreelibrary.com.
- 19. Alonso JE, Volgas DA, Giordano V, Stannard JP (2000) A review of the treatment of hip dislocations associated with acetabular fractures. Clin Orthop Rel Res 377: 32–43.
- 20. Adam P, Labbe JL, Alberge Y, Austry P, Delcroix P, Ficat RP (1985) The role of computed tomography in the assessment and treatment of acetabular fractures. Clin Radiol 36: 13–18.
- 21. Borrelli J Jr, Goldfarb C, Catalano L, Evanoff BA (2002) Assessment of articular fragment displacement in acetabular fractures: a comparison of computerized tomography and plain radiographs. J Orthop Trauma 16: 449–456.
- 22. Rodriguez-Merchan EC (2000) Coxarthrosis after traumatic hip dislocation in the adult.Clin Orthop Rel Res 377: 84-91.
- 23. Brooks RA, Ribbans WJ (2000) Diagnosis and imaging studies of traumatic hip dislocation in the adult. Clin Orthop Rel Res 377: 15–23.
- 24. Schoenecker PL, Manske PR, Sertl GO (1978) Traumatic hip dislocation with ipsilateral femoral shaft fractures. Clin Orthop Rel Res 130: 233–238.
- 25. Yang EC, Cornwall R (2000) Initial treatment of traumatic hip dislocations in the adult. Clin Orthop Rel Res 377: 24–31.
- 26. Rodriguez-Merchan EC (2000) Osteonecrosis of the femoral head after traumatic hip dislocation in the adult. Clin Orthop Rel Res 377: 68–77.
- 27. Hougaard K, Thomsen PB (1986) Traumatic posterior dislocation of the hip prognostic factors influencing the incidence of avascular necrosis of the femoral head. Arch Orthop Trauma Surg 106: 32–35.
- 28. Brav CEA (1962) Traumatic dislocation of the hip. J Bone Joint Surg Am 44: 1115–1134.
- 29. Letournel E, Judet R (1993) Fractures of the acetabulum. Springer, Berlin Heidelberg New York, pp 545–550.
- 30. Upadhyay SS, Moulton A (1981) the long term results of traumatic posterior\ dislocation of the hip. J Bone Joint Surg Br 63B: 548–551.
- 31. Upadhyay SS, Moulton A, Srikrishnamurthy K (1983) an analysis of the late effects of traumatic posterior dislocation of the hip without fractures. J Bone Joint Surg 65B: 150–157.

AUTHORS:

- 1. Ramesh R.
- 2. Tarun Agarwal
- 3. Vamsi Krishna Reddy D.

PARTICULARS OF CONTRIBUTORS:

- Professor, Department of Orthopaedics,
 J. J. M. Medical College, Davanagere.
- 2. Post Graduate, Department of Orthopaedics, J. J. M. Medical College, Davanagere.

3. Post Graduate, Department of Orthopaedics, J. J. M. Medical College, Davanagere.

NAME ADDRESS EMAIL ID OF THE CORRESPONDING AUTHOR:

Dr. Tarun Agarwal, # 241/10, Housing Board Colony, Sonepat-131001, Haryana. E-mail: aggarwal734@gmail.com

> Date of Submission: 14/01/2015. Date of Peer Review: 16/01/2015. Date of Acceptance: 20/01/2015. Date of Publishing: 24/01/2015.